Hyperparathyroïdie Primaire



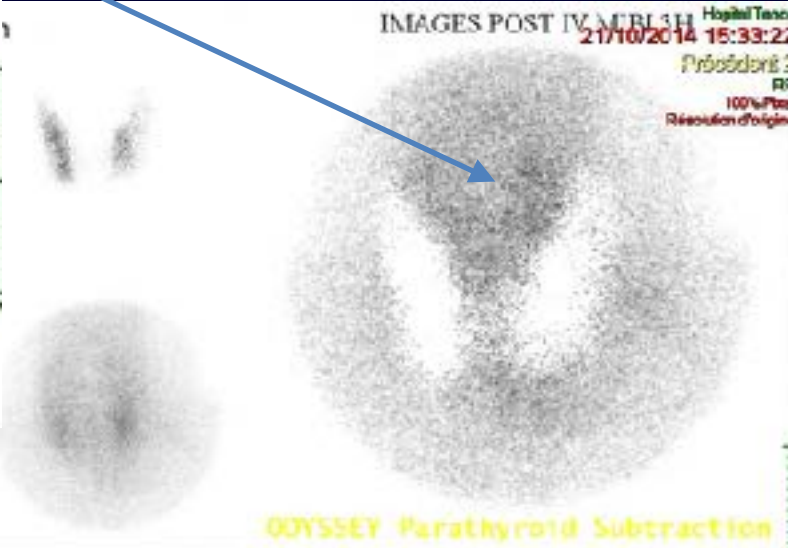

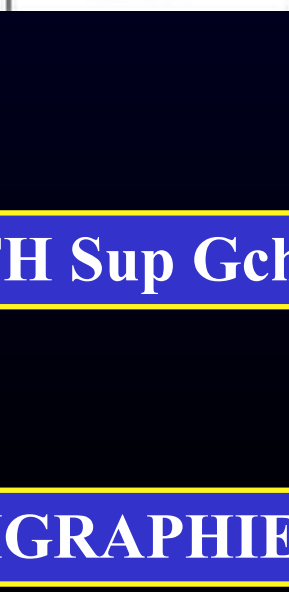

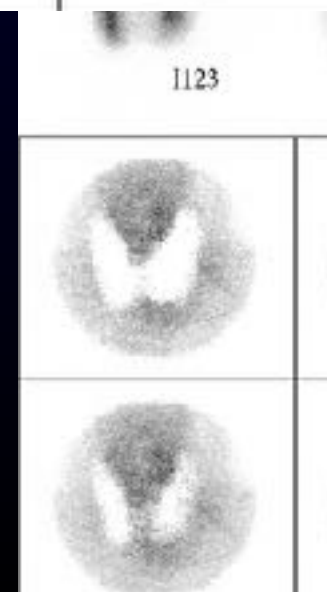

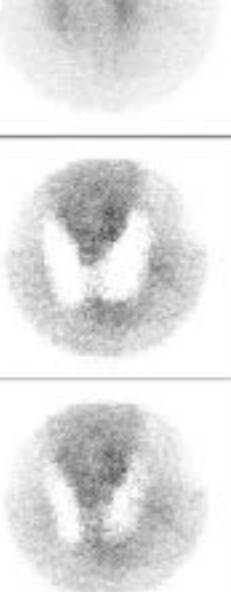

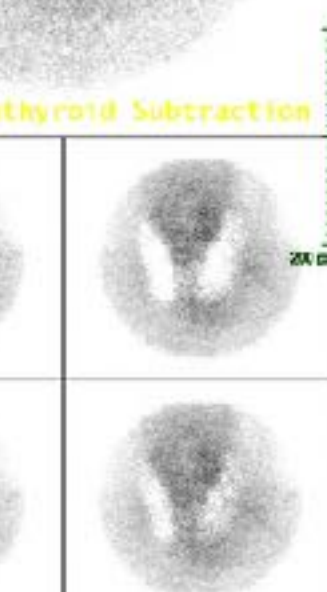

PTH Sup Gche

SCINTIGRAPHIE MIBI

1.3
cm/s

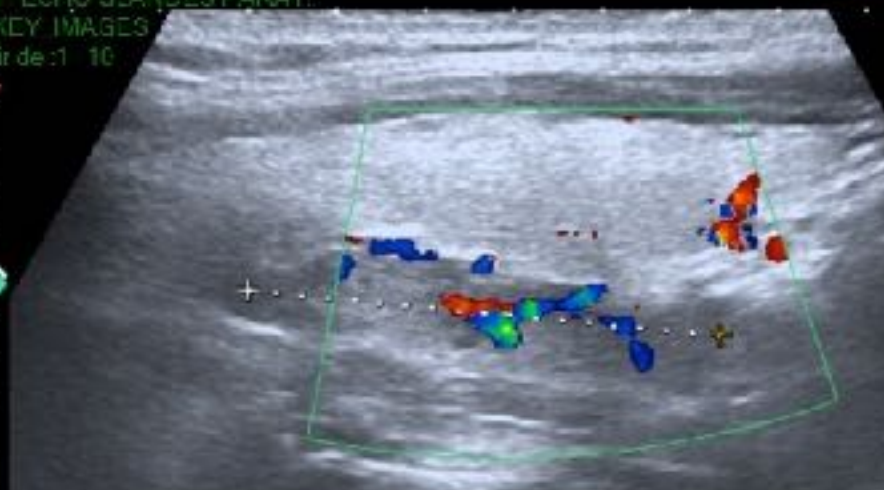

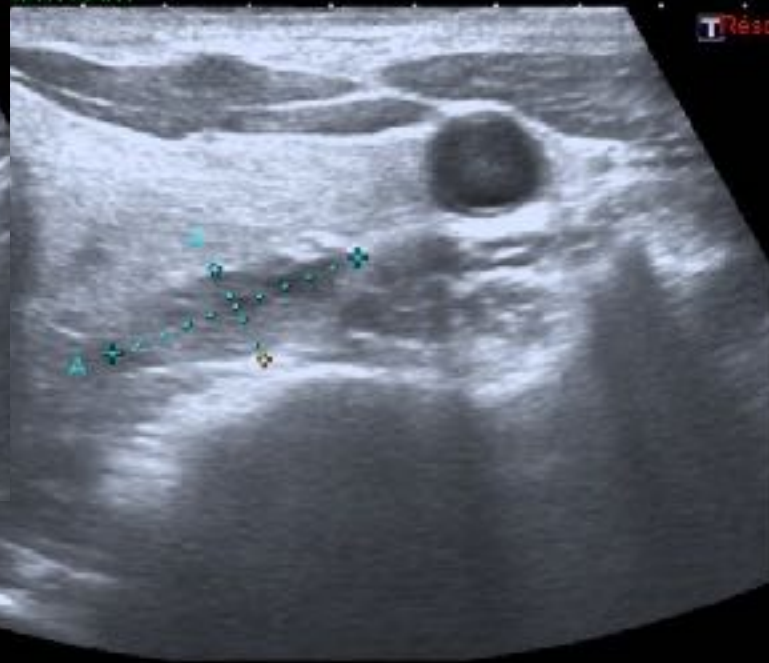

1

2

3

4



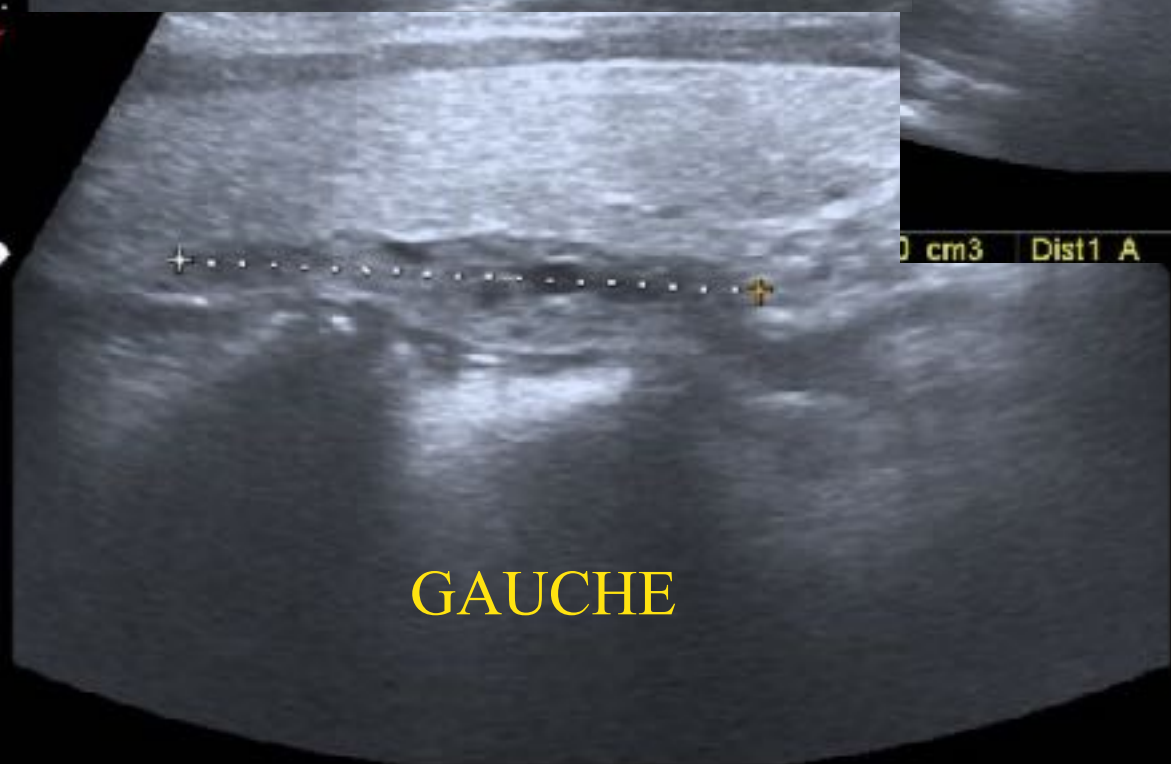

0 cm3 | Dist1 A | 15.9 mm | Dist2 A | 6.2 mm

Volume A	1.4 cm3	Dist1 A	15.9 mm	Dist2 A	6.2 mm
Dist3 A	27.8 mm				

Concordance

Stop ?



Exploration
complète !!!

DROITE

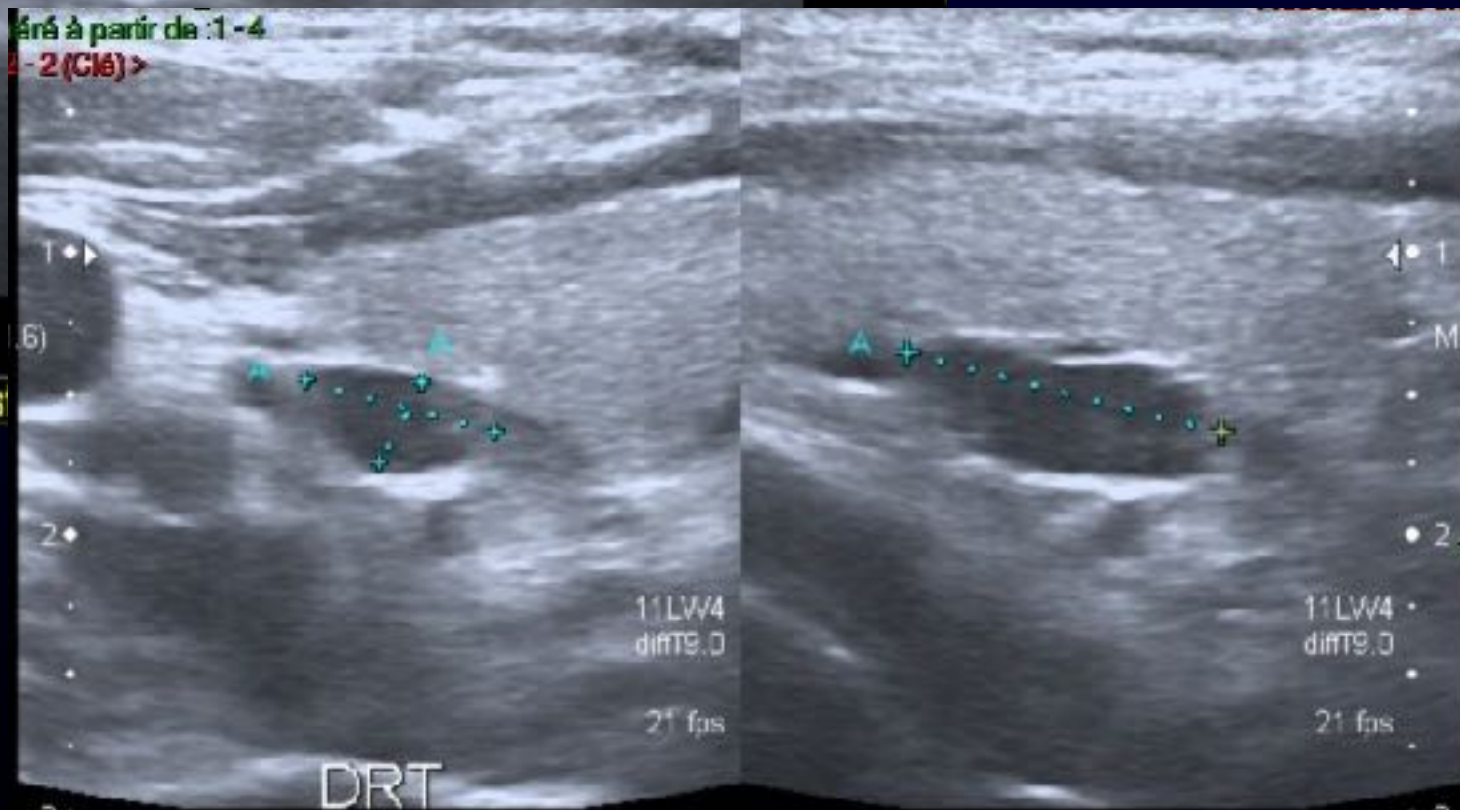

Volume A	0.1 cm ³	Dist1 A	7.0 mm	Dist2 A	3.2 mm
Dist3 A	11.5 mm	Volume		Dist1 B	0.0 mm

Discordance



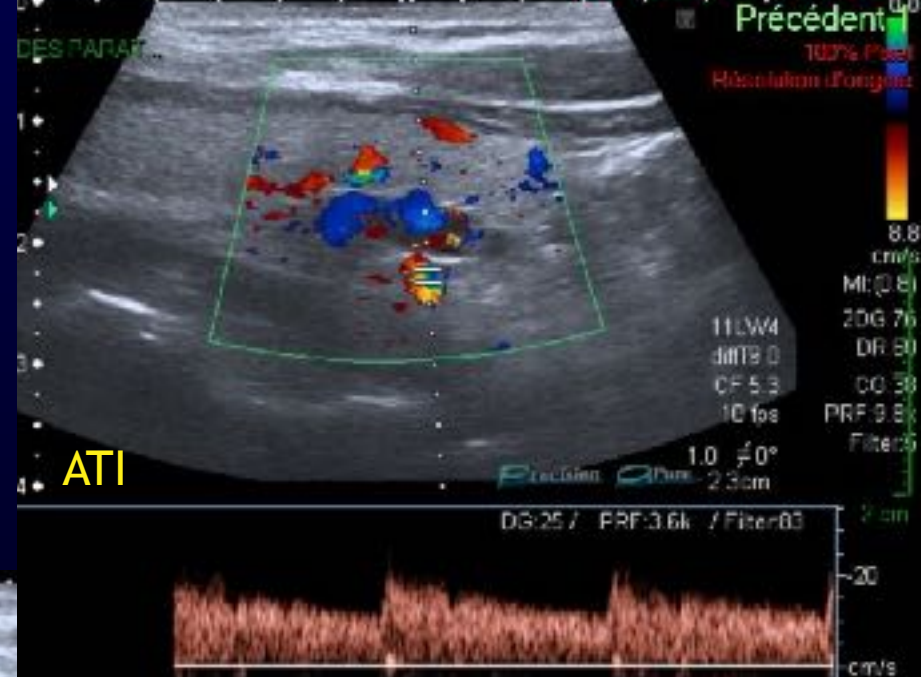

ATI



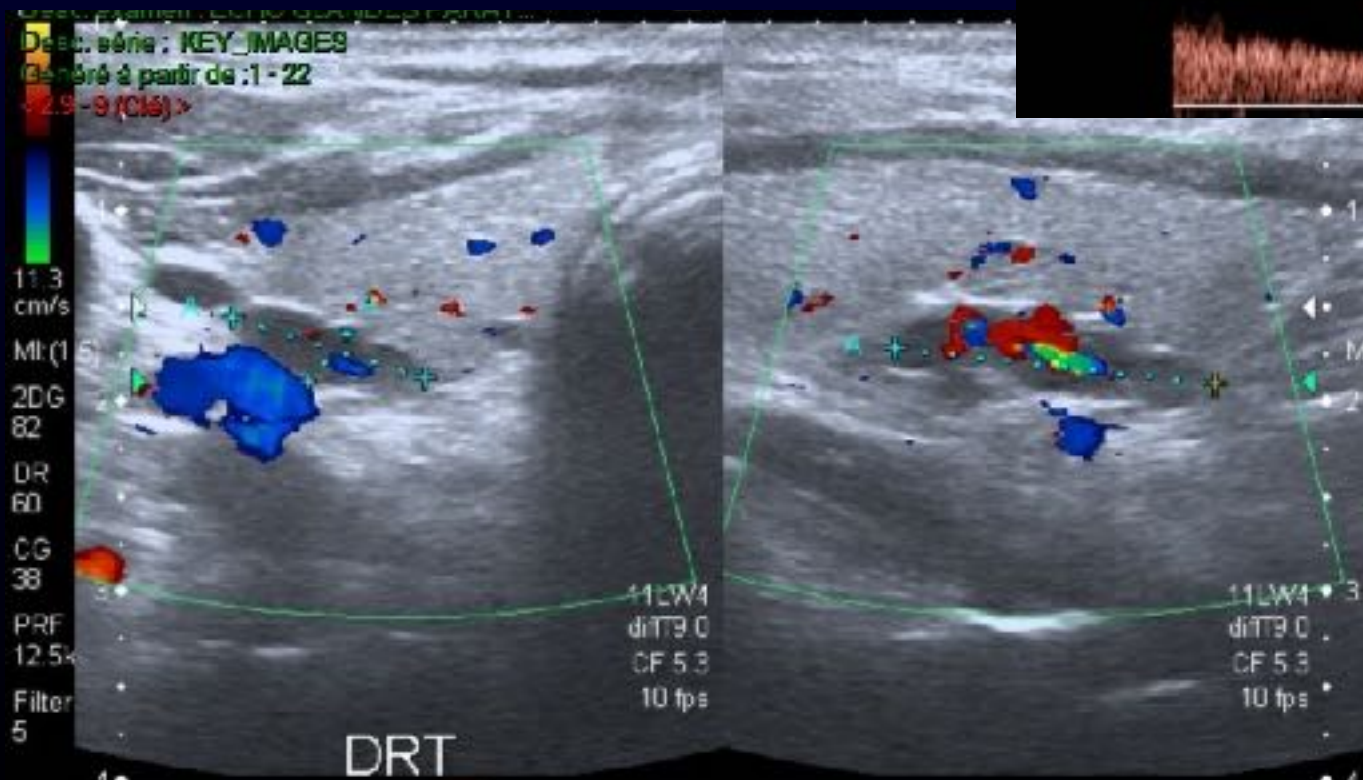

Que proposez vous ?

Volume A	0.3 cm ³	Dist1 A	10.6 mm	Dist2 A	3.2 mm
Dist3 A	16.9 mm	Volume		Dist1 B	0.0 mm